Clinical Outcomes of Ventral Hernia Repair with Ventralex Patch- A Retrospective Study from a Tertiary Care Centre

COELHO VICTOR¹, DK TITUS², BEULAH ROOPAVATHANA³, ABINAYA R NADARAJAN⁴, SUCHITA CHASE⁵, SUKRIA NAYAK⁶

(CC) BY-NC-ND

ABSTRACT

Introduction: There are several described techniques for ventral hernia mesh repair in both laparoscopic and open approach. Both approaches have their own pros and cons. Ventralex patch repair is an open technique using dual mesh in the intraperitoneal plane for ventral hernia repair.

Aim: To describe an open technique with the use of ventalex patch in the repair of selected ventral hernias and to compare the open technique in terms of cost, operating time, complications and duration of hospital stay using Ventral patch and available literature for open and laparoscopic repair.

Materials and Methods: This retrospective study was conducted on 248 patients over a period of seven years who underwent open ventral hernia repair with the Ventralex Patch, at a tertiary care hospital. A retrospective chart review and telephonic interview was conducted postoperatively and at the end of atleast 24 months to assess for outcomes, particularly recurrence. Descriptive statistics reported using frequency and percentage for categorical variables. Continuous variables were reported using mean±Standard Deviation (SD). **Results:** A total of 248 patients underwent hernioplasty with ventralex patch. The mean age was 50.57 years and mean BMI was 28.37 kg/m². The average duration of operation was 27.5 minutes and hospital stay was 2.275 days. The most common defect size was 2 cm (47.2%). The cost analysis of this technique revealed an average cost of INR 35,142 as opposed to an average cost of INR 88,601 for laparoscopic repair (including disposables) and INR 30,174 for open traditional sub-lay repair. Twenty-one patients developed surgical site infection (8.5%), and 27 patients (10.9%) developed seroma formation. A total of six patients developed superficial skin necrosis. The cumulative hernia recurrence rate at the end of 24 months was in 16 patients (6.5%).

Conclusion: Ventralex patch repair is very efficient and effective in the treatment of selective umbilical, periumbilical, epigastric and incisional hernias with a comparable complication profile in terms of short term complications and recurrence rate compared to available literature.

Keywords: Epigastric, Incisional hernias, Paraumbilical, Recurrence, Umbilical

INTRODUCTION

Hernias occurring through the anterior abdominal wall are classified as ventral hernias and further as primary and secondary. Primary ventral hernias include umbilical, epigastric, spigelian, and lumbar hernias, while secondary ventral hernias include the incisional hernias occurring following a previous operation [1]. Ideally, all ventral hernias require mesh repair to prevent recurrence. However, small hernias especially umbilical and paraumbilical, have been managed without a mesh. Mesh repairs particularly for umbilical hernias are associated with recurrence rates of 1%, whereas those of the simple suture technique are associated with a recurrence of upto 16% [2].

Mesh repair has evolved over the years and several studies have been conducted comparing various types of meshes and approaches [2,3]. The introduction of prosthetic meshes post the earlier primary suture closure, resulted in a decrease in recurrence rates from 63% to 32% [3]. Laparoscopic repair with prosthetic mesh also showed good results. Some studies done on umbilical, paraumbilical hernias comparing the open and laparoscopic approach and concluded that though the hospital stay was shorter in the laparoscopic group, there was no significant difference in the short term complications observed [4-6]. However, in general, laparoscopic repairs are associated with smaller scars, less postoperative pain, shorter hospital stay, and less wound related complications like wound infection, but longer operation time and higher disposable material cost compared to the open approach [7].

Several attempts have been made to utilise the pros of both approaches and reduce the cons. One such effort is the use of dual

Journal of Clinical and Diagnostic Research. 2021 May, Vol-15(5): PC01-PC04

mesh patch repair (Ventralex patch). These patches are available in different sizes and are used as intra peritoneal meshes using an open approach. Careful selection of mesh size and patients are important and defect size should be less than 3-4 cm in diameter without divarication of recti to have adequate overlap [8,9]. This is the first series in India reporting the results with the use of reinforced deployment patch of layered lightweight polypropylene, coated with a heat bonded gel of Omega-3 Fatty Acid (O3FA).

This study was conducted to describe an open technique in ventral hernia repair and describe the complication profile of this procedure with specific focus on recurrence rate.

MATERIALS AND METHODS

The present study was a retrospective study which was conducted at the Department of General Surgery Unit IV, Christian Medical College and Hospital, Vellore, Tamil Nadu, India and was approved by Institutional Review Board (approval number 13891 dated 24/03/2021). Data was collected from 1st January 2011 to 31st December 2017 using electronic hospital record data base. Data entry and analysis was done over a period of two months (April 2020-May 2020).

Inclusion criteria: The demographic details of all the patients who had hernia repair with Ventralex patch between January 2011-December 2017 under general surgery unit 4 alone were included in the study.

Exclusion criteria: No patient was excluded within the time period of the study.

Sample size: There were total of 248 patients who underwent hernia repair using a Ventralex patch from January 2011 to December 2017, all of whom were recruited in this study.

Two years after our last hernia repair between 1st January 2020 to 31st March 2020 a telephonic survey and chart review was conducted to enquire about the potential surgical complications that had risen without our knowledge postoperatively.

Prosthesis

The Ventralex Patch prosthesis is a composite poly tetra-fluoro ethylene and polypropylene mesh with an O3FA-coated washer designed to maintain a smooth contact surface for incorporation around the hernia defect [8]. The visceral side of the patch includes an anti-adhesive barrier layer coated with O3FA, and the anterior layer of mesh has a light spray O3FA coating on the monofilaments [Table/Fig-1]. The device also contained two fixation straps that allow the perimeter of the Ventralex Patch to be tightly secured to the abdominal wall and promote uniform incorporation. The fixation straps were to be sutured to the facial sheath using 1-0 Prolene or 2-0 prolene with minimum of 2 sutures and a maximum of 6 sutures based on surgeon's preference [8]. The prosthesis is available in three standard sizes- small, medium, and large.

Procedure

The operative procedure includes making a small incision of 2-5 cm, entering the hernia sac and reducing the content. Next, the hernia patch is placed intraperitoneally and both fixation tabs are anchored to fascia using non-absorbable sutures [Table/Fig-2-6]. Taking extra fixation sutures and facial defect closure is optional. Skin and subcutaneous tissue are closed with absorbable sutures. In few cases author had confirmed the lie and placement of mesh using diagnostic laparoscopy postmesh fixation [Table/Fig-7].

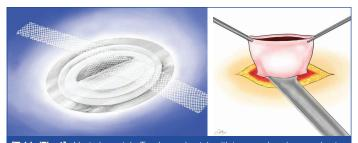

[Table/Fig-1]: Ventralex patch; Two layered patch with inner prolene layer and outer Omega-3 Fatty Acid (O3FA) coated layer. [Table/Fig-2]: Hernial sac. (Images from left to right)

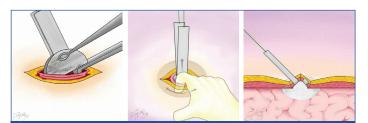

[Table/Fig-3]: Placement of mesh into the peritoneal cavity. [Table/Fig-4]: Positioning of mesh in the peritoneal cavity. [Table/Fig-5]: Anchoring of mesh to the muscle. (Images from left to right)

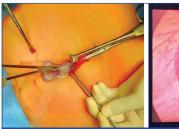

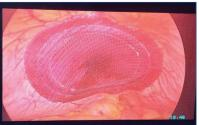

[Table/Fig-6]: Intraoperative image of mesh placement. [Table/Fig-7]: Laparoscopic view of mesh lie in the peritoneal cavity. (Images from left to right)

Data collection: The patients were followed-up postoperatively, at first and third week in the Outpatient Department (OPD) following the operation. During this period, patients were assessed for the wound integrity, presence of necrosis, superficial skin infections, seroma, skin dehiscence, and recurrence. Authors also followed-up with all the patients through a telephonic survey two years after the last hernia repair in the study to look for recurrence and other complications. A total of 207 patients did not require follow-up after three weeks, but were provided with the office telephone number and email address, if ever the need arose. The average laparoscopic and traditional open sublay cost was arrived from data from our institutional electronic record database. This group of patients were not part of the study group. However, they were randomly selected from the electronic hospital data base only for cost-analysis.

STATISTICAL ANALYSIS

Descriptive statistics reported using frequency and percentage for categorical variables. Continuous variables reported using mean±SD. Comparison of mean reported using two independent sample test. Association between categorical variables reported using Chi-square/Fisher's-Exact test. Statistical Package for the Social Sciences (SPSS) 21.0 (IBM Bangalore) software was used.

RESULTS

A total of 248 patients were recruited for this study over a seven year period. The patients' mean age was 50.57 years (minimum being 22 years and maximum being 100 years). Most of them were female {151, (60.89%)}. The mean BMI was 28.37 kg/m², with the minimum being 14 kg/m² and maximum being 49.4 kg/m². The mean duration of the operation was 27.5 minutes and the mean length of hospital stay was 2.275 days (Hospital stay calculated from the day of operation to discharge) [Table/Fig-8]. Total 217 patients (87.5%) were discharged within 4 days' time.

	Maximum	Minimum	Mean					
Age (years)	100	22	50.57					
Sex	97 males	151 females						
BMI (kg/m²)	49.4	14	28.37					
Duration of operation (minutes)	' 35		27.5					
Duration of hospital stay (days)	17	1	2.275 (calculated from date of operation to discharge)					
[Table/Fig-8]: Demographic details.								

There were 126 patients who had pain as their presenting complaint and 246 with swelling as their presenting complaint. Four patients presented with obstruction. There were 74 umbilical hernias (29.8), 107 paraumbilical hernias (43.2%), 11 epigastric hernias (4.4%) and 56 incisional hernias (22.6%) [Table/Fig-9]. Defects were classified into three groups based on size.

Defects smaller than 1 cm comprised of 24.2% (60 cases), defects ranging from 2-4 cm comprised of 73.34% (182 cases), and defects over 4 cm accounted for 0.02% (6 cases) [Table/Fig-9]. The most common defect size was 2 cm (117 patients, 47.2%).

Complications: A total of 21 patients (8.5%) developed surgical site infection of which five were found during hospital stay, 15 in the first week outpatient follow-up and one patient in the second week follow-up. A total of 27 patients (10.9%) had seroma out of which 20 were detected in the first week and seven in the second week of outpatient follow-up. One patient developed an entero-cutaneous fistula and another patient, an infected sinus both were picked up during hospital stay. A total of six patients developed superficial skin necrosis [Table/Fig-10]. A total of 16 hernia recurrences (6.5%; 13 females and 3 males) were reported. All the recurrences occurred within the first year of the operation. There were three recurrences in those patients with umbilical hernias (3/74), seven recurrences noted in patients with para-umbilical hernias (7/107), and six recurrences

Parameter		Number (percentage)		
Type of hernias	Umbilical	74 (29.8%)		
	Paraumbilical	107 (43.2%)		
	Epigastric	11 (4.4%)		
	Incisional	56 (22.6%)		
Defect size	Upto 1 cm	60 (24.2%)		
	2-4 cm	182 (73.34%)		
	>4 cm	6 (0.024%)		
Co- morbidities	Diabetes mellitus	72 (29%)		
	Hypertension	86 (34.7%)		
	Chronic obstructive pulmonary disease	26 (10.5%)		
	Obesity	65 (26.2%)		
	Chronic kidney disease	5 (2%)		
	Previous operations	135 (54.7%)		

ComplicationsNumbers (Percentage)Recurrences16 (6.5%)Surgical site infections21 (8.5%)Seroma27 (10.9%)Entero-cutaneous fistula1 (0.004%)Infected sinus1 (0.004%)Skin necrosis6 (2.4%)[Table/Fig-10]: Presence and percentage of postoperative complications.

noted in patients with incisional hernias (6/56) [Table/Fig-10]. There were no recurrences noted in patients with epigastric hernia repairs. Of the patients with recurrences, two were previously diagnosed with Chronic Obstructive Pulmonary Disease (COPD), and four with diabetes mellitus. Seven patients were obese and had a BMI greater than 30 kg/m². Cost analysis was done on in-patient hospital bill including disposables for all 248 patients which showed an average cost of INR.35,142/-.

DISCUSSION

In the present study, 248 patients who underwent an open ventral hernia repair were investigated over a 2-7 year duration. There were a total of 16 recurrences (6.5%) documented during this study period. Study group was unique as it involved primary and incisional ventral hernias with a majority of them having a defect size of 2-3 cm. In literature there are no studies comparing laparoscopic or open mesh repair in this sub group of hernias. However, a meta-analysis of laparoscopic vs open repair for umbilical, paraumbilical hernias revealed that laparoscopic repair may be associated with a lower risk of wound infection, wound dehiscence, and shorter length of stay, lower recurrence but longer operative time and higher disposable cost [10]. However, meta-analysis of Randomised Controlled Trials (RCTs) alone on ventral hernias did not show any difference in recurrence rate [11].

Theoretically, this approach appears to have the advantage of both laparoscopic approach (less hospital stay and smaller scar) and

open approach (shorter operation time and less disposable cost) in small defect hernias (\leq 4 cm). However, it is important to know whether short and long term complications are comparable to other repairs. There are similar studies in literature using ventral patch repair for small hernias. [Table/Fig-11] shows the comparison of present study complications with similar studies [8,12-17].

Among short-term complications, wound morbidity in the form of seroma, skin necrosis, and wound infection have been the major hurdles in the use of mesh for small ventral hernias. Present study showed a wound infection rate in 8.5% and skin necrosis in 2.4%. A total of 10.9% of patients went on to develop a seroma. Similar studies in literature were retrospective studies with poor documentation of seroma formation, skin necrosis or haematoma formation. Most of the studies have documented surgical site infection ranges from 2-8% [12-17]. In the present study wound infection rate and other local complications were slightly higher compare to available literature. However, none of these wound complications lead to reoperation or mesh exit. In general wound infection rate for open repair was 23.4% and 4.4% for laparoscopic repair in ventral hernias [11,18]. In present study wound infection rate was between these values, however they are not comparable because of heterogenity of patients. Present study is the first of its kind to extensively document clinical data regarding Ventral Patch use from the sub-continent of India. The observed recurrence rate of 6.5% (Median follow-up 54 months) reported in present study is comparable to that reported by the regional cohort study from the Danish Hernia Database (up to 10%) over 43 months [19]. Similar studies with ventralex patch or other patch repairs showed recurrence rate varies from 2% to 14.8% comparable to present study results [12-15].

As described in the procedure, this technique uses a smaller incision compared to the traditional open approach because creation of a subcutaneous or pre-peritoneal plane for mesh placement is unnecessary. Ventral hernia repair using open or laparoscopic technique the average operation time varies between 100-110 minutes [18]. The average operation time for this procedure varies from 15 minutes to 45 minutes. However, hernias with defects of more than 4 cm or divarication of recti ideally cannot be repaired using this technique.

The average duration of operation in present study was 27.50 minutes which is shorter or comparable to similar studies with ventral patch repair [12-17]. Average length of hospital stay for ventral hernias in literature is three days for laparoscopic repair and five days for open repair. The mean duration of hospital stay in present study was 2.275 days. Similar studies with patch repair showed median hospital stay of 2-3.3 days [12,13,15-17]. Some studies have done these operations as day care surgeries with a median hospital stay of one day [12,16]. Thirty percent of present study operations were done as day-care procedures with 8 hours' hospital stay.

The cost analysis of this technique revealed an average cost of INR 35,142/- from 248 patients. Thirty patients each who underwent laparoscopic and traditional open sublay mesh repair under the same

Study	Type of study	Number of patients	Wound infection	Operation time	Hospital stay	Period of follow-up	Recurrence rates
Hadi HI et al., [12]	ladi HI et al., [12] Prospective single centre study		5.8%	30 minutes	1day	4-26 months	2%
Vychnevskaia K et al., [13]	Prospective single centre study	101	2%	33 minutes	2 days	Mean is 28.5 months	2%
lversen E et al., [14]	Retrospective chart review	152	3.3%	39 minutes	NA	Mean 15.6 months	2.6%
Berrevoet F et al., [15]	Prospective single centre study	126	4	36.2±15.6 minutes	0-2 days	Median 25 months	2.8%
Martin DF et al., [16]	Retrospective chart review	88	2.2%	52 minutes	1 day	Median 27 days	0%
Tollens T et al., [8]	Retrospective chart review	176	3%	NA	NA	Mean follow up 49 months	8.9%
Ambe P et al., [17]	Retrospective chart review	57	7.01%	30.7minutes	3.3 days	5-19 months	1.7%
Present study	Retrospective chart review	248	8.5%	27.50 minutes	2.275 days	2 years - 7 years	6.5%

Journal of Clinical and Diagnostic Research. 2021 May, Vol-15(5): PC01-PC04

unit were randomly selected from the hospital electronic database for cost-analysis from the time of admission to discharge. This revealed an average cost of INR 88,601/- for laparoscopic repair (including disposables) and INR 30,174/- for open regular sub-lay repair. In literature, laparoscopic repair is associated with increased disposable costs and hospital expenditure compared to open repair [20]. But overall healthcare expenditure was comparable to open repair because of short hospital stay and early return to normal life [20,21]. The use of the Ventralex Patch has the advantage of shorter hospital stay and early return to normal life with less disposable cost thus reducing the overall hospital expenditure further. In the present study short and long-term complications were comparable to several studies where similar mesh patches used [12-17]. Duration of operation, hospital stay was also comparable to similar studies and less than conventional open or laparoscopic techniques [12-17].

Limitation(s)

The follow-up was 100%, it was a telephonic conversation rather than having a clinical or radiological examination for recurrence.

CONCLUSION(S)

Ventralex patch repair is very efficient and effective in the treatment of selective umbilical, periumbilical, epigastric, and incisional hernias with a comparable complication profile in terms of short term complications and recurrence rate compared to available literature.

Authors would have like to conduct this study as a randomised controlled trial by assigning the patients either the hernia patch open sub lay mesh repair, or laparoscopic mesh repair.

Acknowledgement

Authors would like to thank Dr. Joshua Abishek Christudoss who helped with the editing of this manuscript, Dr. Lingala Joel Prathap Raju who designed the images used in the manuscript and Miss. Grace Rebekah our statistician who helped with statistical analysis.

REFERENCES

- Muysoms FE, Miserez M, Berrevoet F, Campanelli G, Champault GG, Chelala E, et al. Classification of primary and incisional abdominal wall hernias. Hernia. 2009;13(4):407.
- [2] Christoffersen MW, Helgstrand F, Rosenberg J, Kehlet H, Strandfelt P, Bisgaard T. Long-term recurrence and chronic pain after repair for small umbilical or epigastric hernias: A regional cohort study. Am J Surg. 2015;209(4):725-32.
- [3] Burger JW, Luijendijk RW, Hop WC, Halm JA, Verdaasdonk EG, Jeekel J. Longterm follow-up of a randomised controlled trial of suture versus mesh repair of incisional hernia. Ann Surg. 2004;240(4):578-83; discussion 583-85.

- [4] Solomon TA, Wignesvaran P, Chaudry MA, Tutton MG. A retrospective audit comparing outcomes of open versus laparoscopic repair of umbilical/ paraumbilical herniae. Surg Endosc. 2010;24(12):3109-12.
- [5] Shaikh I, Willder JM, Kumar S. Same day discharge, surgical training and early complications after open and laparoscopic repair of primary paraumbilical hernia. Hernia. 2013;17(4):505-09.
- [6] Purushotham B, Madhu S. Comparative study between laparoscopic and open repair of umbilical and para umbilical hernia. Int Surg J. 2015;2(2):204-13.
- [7] Forbes SS, Eskicioglu C, McLeod RS, Okrainec A. Meta-analysis of randomised controlled trials comparing open and laparoscopic ventral and incisional hernia repair with mesh. Br J Surg. 2009;96(8):851-58.
- [8] Tollens T, Den Hondt M, Devroe K, Terry C, Speybroeck S, Aelvoet C, et al. Retrospective analysis of umbilical, epigastric, and small incisional hernia repair using the VentralexTM hernia patch. Hernia. 2011;15(5):531-40.
- [9] Berrevoet F, Doerhoff C, Muysoms F, Hopson S, Muzi MG, Nienhuijs S, et al. A multicenter prospective study of patients undergoing open ventral hernia repair with intraperitoneal positioning using the monofilament polyester composite ventral patch: Interim results of the PANACEA study. Med Devices (Auckl). 2017;10:81-88.
- [10] Hajibandeh S, Sreh A, Khan A, Subar D, Jones L. Laparoscopic versus open umbilical or paraumbilical hernia repair: A systematic review and meta-analysis. Hernia. 2017;21:905-16.
- [11] Castro PM, Rabelato JT, Monteiro GG, Guerra GC, Mazzurana M, Alvarez GA. Laparoscopy versus laparotomy in the repair of ventral hernias: Systematic review and meta-analysis. Arq Gastroenterol [online]. 2014;51(3):205-11.
- [12] Hadi HI, Maw A, Sarmah S, Kumar P. Intraperitoneal tension-free repair of small midline ventral abdominal wall hernias with a ventralex hernia patch: Initial experience in 51 patients. Hernia. 2006;10:409-13.
- [13] Vychnevskaia K, Mucci-Hennekinne S, Casa C, Brachet D, Meunier K, Briennon X, et al. Intraperitoneal mesh repair of small ventral abdominal wall hernias with a ventralex hernia patch. Dig Surg. 2010;27:433-35.
- [14] Iversen E, Lykke A, Hensler M, Jorgensen LN. Abdominal wall hernia repair with a composite ePTFE/polypropylene mesh: Clinical outcome and quality of life in 152 patients. Hernia. 2010;14(6):555-60.
- [15] Berrevoet F, Van den Bossche B, de Baerdemaeker L, de Hemptinne B. Laparoscopic evaluation shows deWciencies in memory ring deployment during small ventral hernia repair. World J Surg. 2010;34:1710-15.
- [16] Martin DF, Williams RF, Mulrooney T, Voeller GR. Ventralex mesh in umbilical/ epigastric hernia repairs: Clinical outcomes and complications. Hernia. 2008;12:379-83.
- [17] Ambe P, Meyer A, Köhler L. Repair of small and medium size ventral hernias with a proceed ventral patch: A single centre retrospective analysis. Surg Today. 2013;43:381-85.
- [18] Rogmark P, Petersson U, Bringman S, Eklund A, Ezra E, Sevonius D, et al. Short-term outcomes for open and laparoscopic midline incisional hernia repair: A randomised multicenter controlled trial: The ProLOVE (prospective randomised trial on open versus laparoscopic operation of ventral eventrations) trial. Ann Surg. 2013;258(1):37-45.
- [19] Helgstrand F, Jorgensen LN. The Danish Ventral Hernia Database- A valuable tool for quality assessment and research. Clin Epidemiol. 2016;18:719-23. Published 2016 Oct 25. Doi: 10.2147/CLEP.S99501.
- [20] Soliani G, De Troia A, Portinari M, Targa S, Carcoforo P, Vasquez G, et al. Laparoscopic versus open incisional hernia repair: A retrospective cohort study with costs analysis on 269 patients. Hernia. 2017;21,609-18.
- [21] Ecker BL, Kuo L, Simmons KD, Fischer JP, Morris JB, Kelz RR. Laparoscopic versus open ventral hernia repair: One-year outcomes and cost analysis using state-wide claims data. Surg Endosc. 2016;30(3):906-15.

PARTICULARS OF CONTRIBUTORS:

- 1. Assistant Professor, Department of General Surgery, Christian Medical College Hospital, Vellore, Tamil Nadu, India.
- 2. Assistant Professor, Department of General Surgery, Christian Medical College Hospital, Vellore, Tamil Nadu, India.
- 3. Associate Professor, Department of General Surgery, Christian Medical College Hospital, Vellore, Tamil Nadu, India.
- 4. Assistant Professor, Department of General Surgery, Christian Medical College Hospital, Vellore, Tamil Nadu, India.
- 5. Professor, Department of General Surgery, Christian Medical College Hospital, Vellore, Tamil Nadu, India.
- 6. Professor, Department of General Surgery, Christian Medical College Hospital, Vellore, Tamil Nadu, India.

NAME, ADDRESS, E-MAIL ID OF THE CORRESPONDING AUTHOR:

Dr. DK Titus, Surgery, Unit 4 Office, Paulbrand Building, Vellore-632004, Tamil Nadu, India. E-mail: titusdk@gmail.com

AUTHOR DECLARATION:

- Financial or Other Competing Interests: None
- Was Ethics Committee Approval obtained for this study? Yes
- Was informed consent obtained from the subjects involved in the study? No
- For any images presented appropriate consent has been obtained from the subjects. No
- PLAGIARISM CHECKING METHODS: [Jain H et al.]
- Plagiarism X-checker: Nov 19, 2020
- Manual Googling: Mar 24, 2021
- iThenticate Software: Apr 13, 2021 (12%)

Date of Submission: Nov 17, 2020 Date of Peer Review: Dec 30, 2020 Date of Acceptance: Apr 03, 2021 Date of Publishing: May 01, 2021

ETYMOLOGY: Author Origin